# Quest for An Ideal, Simple and Cost-Effective Stain for Morphological Assessment of Sperms

HEMALATHA ANTHANAHALLI LINGAPPA<sup>1</sup>, ABHISHEK MANDYA GOVINDASHETTY<sup>2</sup>, ANOOSHA KRISHNAMURTHY<sup>3</sup>, ASHOK KAGATHUR PUTTAVEERACHARY<sup>4</sup>, SANJAY MANCHAIAH<sup>5</sup>, INDIRA CHANNAGANGAPPA SHIMOGA<sup>6</sup>, SUSHMA HULIKERE MALLARADHYA<sup>7</sup>,SARVESH BALLEKOPPA MUKUNDA GOWDA<sup>8</sup>

#### ABSTRACT

**Background:** Recent alarming trends of a substantial rise in the number of cases of infertility with as many as 30-40% being attributed to male-factor associated causes have created a need for further studies and advancements in semen analysis. Despite the focus on semen analysis over the years, assessment of sperm morphology has not been given due importance although it is a simple, standard and baseline diagnostic modality. It can be used to predict the need and outcome of Artificial Reproductive Techniques such as Invitro Fertilization, Gamete Intra Fallopian Tube Transfer and Intra Cytoplasmic Sperm Injection.

**Aim:** To find the ideal, simple and cost-effective basic stain for assessment of sperm morphology in a rural tertiary care set- up where advanced equipment for assessment of sperm morphometry are inaccessible.

**Materials and Methods:** An updated way of determining sperm shape is called the Kruger's strict morphology method. Keeping this as the standard criterion, we studied semen samples of 62 healthy male subjects using four basic staining techniques and the consensus of four independent observers was tabulated.

**Results:** We found that Haematoxylin and Eosin stain was the best stain for assessment of sperm head morphology. Rapid Papanicolau stain was the most ideal, simple and cost-effective stain for overall assessment of sperm morphology.

**Conclusion:** Sperm morphology assessment remains the baseline necessity for the diagnosis and management of male factor associated infertility when advanced techniques are unavailable, inaccessible or unaffordable.

#### **INTRODUCTION**

Approximately 15% of married couples have infertility problems. Twenty percent of them originate from men, 30%-40% originate from both men and women. So, one half of the infertility couples have male-factor associated infertility [1].

Assessment of sperm morphology is the most important criterion for determining the quality of a semen sample. The goal of identifying an ideal technique for sperm staining is to ease the visualization of cells and provide a better identification of the abnormalities. This is an important factor for successful fertilization and early embryonic development in assisted reproductive techniques [2].

The accuracy of sperm morphology assessment depends on careful smear preparation, fixation and staining since these procedures can affect the sperm dimensions significantly.

Many staining methods such as Haematoxylin & Eosin, Giemsa, Papanicolau, Eosin- Nigrosin and Leishmann have been used for sperm staining. Some of the commercially available stains such as Shorr, Janus Green and Sperm Blue are too expensive to be routinely used in developing countries like India [3].

A few stains may cause a slight change in the measurement values of spermatozoa because fixatives may shrink the cells a little [4]. This creates a need for an ideal, simple, and cost effective staining method which also does not alter the sperm morphology for an accurate evaluation of the same. Sensing this need, we employed four different simple and affordable staining methods in this study and compared the results to determine the ideal staining method to accurately evaluate the sperm morphology which satisfies all these criteria.

#### Keywords: Basic stains, Morphology, Spermatozoa

# **OBJECTIVES OF THE STUDY**

- 1. To compare the morphological quality of sperms by using different basic stains under light microscopy.
- To find the ideal, simple and cost-effective basic stain for assessment of sperm morphology in a rural tertiary care setup where expensive stains are unaffordable and advanced equipment for assessment of sperm morphometry are inaccessible.

## **MATERIAL AND METHODS**

In this prospective study between October 2014 to December 2014, semen samples were collected from 62 healthy men of reproductive age group at the central laboratory attached to the Department of Pathology, Sri Adichuchanagiri Institute of Medical sciences, B. G. Nagar, India.

Initially, wet mount preparations of the semen samples were studied, followed by assessment of sperm count on improved Neubauer's chamber.

Four smears were prepared from the collected samples, three of which were dried at room temperature for staining by H&E, Giemsa and Eosin-Nigrosin stains. The fourth smear was fixed in ethyl alcohol for staining by rapid Papanicolau stain. All the smears were analysed by four independent observers.

#### **Inclusion Criteria**

- 1. Healthy men in the reproductive age group.
- 2. Properly prepared, fixed and evenly stained smears are included.

Hemalatha Anthanahalli Lingappa et al., Quest For An Ideal, Simple and Cost- Effective Stain For Morphological Assessment of Sperms

#### **Exclusion Criteria**

- 1. Samples from subjects who have not adhered to the required period of sexual abstinence (2-7 days).
- 2. Subjects with significant co-morbidities like diabetes mellitus and hypertension.

#### RESULTS

Semen samples were collected from 62 healthy men in the reproductive age group at our tertiary care centre. General physical examination of all the subjects was carried out and no co-morbidities were found. The samples collected were allowed a liquefaction time of minimum 30 minutes and maximum of 1 hour at a temperature of 37°C. Wet mount preparations were studied and the sperm count was assessed by the improved Neubauer's chamber and the following observations were made [Table/Fig-1].

Four smears were prepared from each of the samples, three of which were air-dried to be stained with H&E, Giemsa and Eosin-Nigrosin and one was fixed in ethyl alcohol for staining with rapid Papanicolau stain.

Assessment of morphology was conducted by four different observers including, a Professor and Head of Department of Pathology with 29 years of experience, an Associate Professor of Pathology with 7 years of experience, an Assistant Professor of Pathology with 3 years of experience and a Junior Resident with 2 years of experience in semen analysis. Every observer was required to independently assess the four morphological components of the sperm namely acrosome, head, middle piece and tail of the 62 subjects which were separately stained by Haematoxylin and Eosin, Giemsa, Eosin-Nigrosin and rapid Papanicolau and grade the clarity of sperm morphology under four categories namely-Very clear, Clear, Not clear and Pale or Poorly stained by adopting a scoring system formulated by our research team [Table/Fig-2] and the results were tabulated [Table/Fig-3]. The stained smears were examined under the light microscope and the following observations were made keeping the Kruger's Strict morphology method as the standard criterion.

The acrosomal morphology was extremely clear on smears studied using Harris' Haematoxylin and Eosin Y stain. The stain was uniformly distributed on the head with dark purple condensation. The middle piece and tail morphology were clearly identified as well which enabled easy evaluation of the morphological detail.

SPERM MORPHOLOGY	NUMBER OF PATIENTS (n=62)	PERCENTAGE
Normozoospeermia	28	45.16%
Oligozoospermia	17	27.42%
Necrozoospermia	05	8.06%
Teratozoospermia	12	19.35%

[Table/Fig-1]: Sperm counts of the 62 study subjects

CLARITY	SCORE					
Very clear	3					
Clear	2					
Not clear	1					
Pale/ poorly stained	0					
[Table/Fig.2]: Scoring system formulated and utilized by the research team						

[Table/Fig-2]: Scoring system formulated and utilized by the research team

Staining Technique	Acrosome	Head	Middle Piece	Tail			
Hematoxylin & Eosin	Very clear	Very clear	Not clear	Clear			
Giemsa	Very clear	Clear	Not clear	Not clear			
Eosin-Nigrosin	Clear	Clear	Pale	Pale			
Rapid Papanicolau	Very clear	Very clear	Clear	Clear			
[Table/Fig-4]: Results of consensus of sperm morphology assessment using various staining techniques							

The spermatozoa stained using Giemsa took up a dark blue purple hue. The acrosomal condensation and the head morphology were seen very clearly but the middle piece and the tail were not. In Giemsa stain the spermatozoa which stained pink in the head was an additional finding. Eosin-Nigrosin stain was used for distinction between live and dead sperms. The stain is taken up by dead sperms since viable cells with intact cell membrane do not take up the stain and appear white. The head of non-viable sperms with damaged cell membrane take up the dye and were stained pink. Our results showed similar findings [Table/Fig-4].

The acrosomal condensation and the head morphology were very clearly seen on rapid Papanicolau stained smears. The middle piece and tail morphology were clearly appreciable. Additionally, this stain helped in the separation of immature germ cells.

#### DISCUSSION

Assessment of sperm morphology as a component of semen analysis is one of the most important steps in the evaluation of male infertility. Morphology of spermatozoa is a vital criterion for successful fertilization and early embryonic development in assisted reproductive techniques such as Invitro Fertilization (IVF), Gamete Intra Fallopian Tube Transfer (GIFT) and Intra Uterine Insemination (IUI) [5].

The most important morphological classifications for spermatozoa are Final Tygerberg Classification Criteria described by Kruger in 1986 and the new WHO semen analysis parameters of 2010 [Table/Fig-5]. As described by Kruger, the head, neck, middle piece and tail sections of the sperm should have no abnormalities, the head should have smooth and oval boundaries with an acrosomal coating of 70%. The sperm head should be 4-5  $\mu$ m long and 2.5-3.5 $\mu$ m wide. The average length of the tail should be 45  $\mu$ m. The middle part must be thin and long (1.5 times the length of the head) with a width less than 1 mm. The tail should be thinner than the middle piece, flat, not wrinkled and should not contain broken parts or cytoplasmic debris [6-8].

PARAMETERS	REFERENCE VALUES				
Volume	1.5 mL				
рН	± 7.2				
Sperm concentration	≥15 X 10 <sup>6</sup> spermatozoa/mL				
Total sperm number	≥40 X 10 <sup>6</sup> spermatozoa per ejaculate or more				
Motility	≥50% total motility or ≥32% progressive motility				
Morphology	WHO: >4% normal				
Vitality	≥50% or more live, i.e. excluding dye				
[Table/Fig-5]: Normal values for semen parameters according to new WHO semen analysis parameters [7]					

Stain used	Head			Acrosome			Middle Piece				Tail					
	А	В	С	D	А	В	С	D	А	В	С	D	Α	В	С	D
Hematoxylin & Eosin	186	184	186	185	186	186	185	185	61	62	62	61	124	123	123	123
Giemsa	186	186	185	185	124	123	124	123	62	61	61	62	62	62	61	61
Eosin-Nigrosin	123	124	124	123	124	123	124	123	15	16	15	14	14	16	15	16
Rapid Papanicolau	186	185	186	185	185	186	186	185	124	123	123	122	124	123	123	123

[Table/Fig-3]: Tabulated results of the 62 subjects by four independent observers using the scoring system formulated by our research team

www.jcdr.net

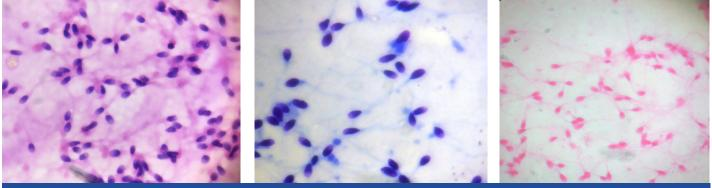

[Table/Fig-6]: Spermatozoa stained by Haematoxylin & Eosin, showing very clear morphology of head of sperms (1000X) [Table/Fig-7]: Spermatozoa stained by Giemsa showing very clear morphology of head but middle piece & tail are not visible (1000X) [Table/Fig-8]: Smear from a subject with necrozoospermia showing dead sperms which appear pink on eosin stain, having taken up the dye due to damaged cell membrane (1000X)

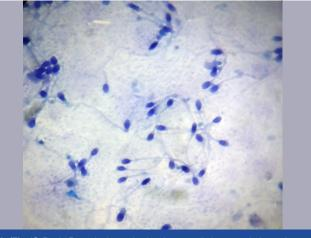

[Table/Fig-9]: Rapid Papanicolau stain showing overall clear morphology of sperms (1000X)

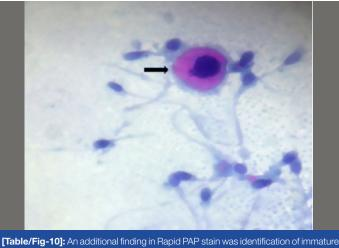

germ cells (Black arrow), (1000X)

One of the criteria for a good staining method is that, processes involved such as fixation should cause as little change to sperm morphology as possible [9].

The study by Emine Aksoy et al., indicates that Papanicolaou stain is the standard stain for human sperm morphology assessment by both the WHO and the Tygerberg Strict Criteria. Despite the extensive application of PAP for staining human sperms and its suitability for automated sperm morphology analysis, the procedure involves processing through more than 20 steps and more than 12 different chemical solutions. It is not only time consuming, but alcohol fixation and alcohol or xylene dehydration may cause cell shrinkage [4].

The Diff- Quick stain and Giemsa staining procedures are rapid methods for evaluating sperm morphology and sperm chromatin status. They involve fixation followed by staining with two staining solutions. Despite the findings that Diff- Quick causes sperm swelling and background staining, it is recommended by WHO for human sperm morphology assessment [10].

Eosin-Nigrosin staining developed for "Live-dead" staining of sperm also has been used to assess sperm morphology for many animal species. However, this stain does not clearly differentiate the various components of the sperm [4]. The present study has been undertaken for comparative assessment of morphology of sperms by using Haematoxylin and Eosin, Giemsa, Rapid Papanicolaou stain and Eosin-Nigrosin stains [Table/Fig-6-10].

Of all the seminal parameters such as concentration, motility and morphology, one of the most powerful indicators of both invitro and invivo fertility remains the morphology. Although the importance of this parameter has been recognised, limitations such as lack of standardization in preparation, evaluation and staining techniques, the true potential of this parameter has not been tapped. The advent of Computer Aided Semen Analysis (CASA) has eased the process of evaluation of sperm morphology but rural tertiary care centres like ours still rely on manual microscopic examination for determination of sperm morphology. Hence, assessment of sperm morphology with an ideal, simple and cost-effective stain becomes vital and pertinent. With the increase in number of Artificial Reproduction Techniques which have come into vogue such as Invitro Fertilization (IVF), Gamete Intra-Fallopian Tube Transfer (GIFT), Intra Cytoplasmic Sperm Injection (ICSI), Intra Uterine Insemination (IUI) and Intracytoplamic Morphologically selected Sperm Injection (IMSI), accurate assessment of sperm morphology is quintessential even in the centres with modern and advanced technologies [4,5].

Morphologically, the sperm is divided in to three main parts-head, middle piece and tail. The head is capped by an acrosome which should ideally occupy 40-70% of the total head area. The acrosome contains enzymes required for penetration of the oocyte and thus plays a vital role during fertilization. The middle piece is packed with mitochondria which provide the energy required for movement of the sperm [6].

Many staining techniques have been employed for staining spermatozoa. Garcia-Herreros et al., concluded that Haematoxylin is the best staining method for the evaluation of sperm heads. Our observations were concurrent with this study regarding to staining of sperm heads [11].

Tartaglione and Ritta observed that Giemsa stain was ideal for sperm morphology evaluation since it contributed to assessment of good quality semen and favourable result in IVF. We observed that even though the morphology of the sperm head was very clear by Giemsa, the middle piece and tail morphology were not clear and thus not compatible with the other studies [12].

Eosin-nigrosin stain is used to identify dead sperms and calculate the percentage of dead and live sperms in cases of oligozoospermia and necrozoospermia. The dead sperms have a damaged cell membrane and thus take up the pink stain whereas, live sperms which have an intact cell membrane appear white. This is especially useful in cases where the subjects and the treating physicians are in a dilemma whether to adopt Artificial Reproductive Techniques or not [8].

Papanicolau stain was regarded as the best stain for assessment of sperm morphology in the study by Emine Aksoy et al., However, the staining process was considered to be time consuming [4]. In our study, we adopted the use of rapid Papanicolau stain which includes a nuclear stain and a cytoplasmic stain. The smears have to be placed in the aforementioned stains for a duration of 90 seconds each, which would therefore mean a turnaround time of less than 5 minutes per smear which took care of the limitation of excessive time factor which was the major drawback highlighted by the study by Emine Aksoy et al., The morphology of the head and acrosome were very clear and the middle piece and tail were clearly seen on rapid Papanicolau stained smears.

### LIMITATION

The only limitation that we observed in our study was that, these observations were subjective and discrepancies and differences of opinions are possible owing to inter- observer variations.

#### CONCLUSION

Rapid Papanicolau stain was found to be the ideal, simple and cost effective stain for assessement of overall sperm morphology in a rural tertiary care set-up. Haematoxylin stain was observed to be the best stain for assessement of sperm heads. However, a small margin has to be provided for inter-observer variations. Sperm morphology assessment remains the baseline necessity for the diagnosis and management of male factor associated infertility when advanced techniques are unavailable, inaccessible or unaffordable.

# ACKNOWLEDGEMENT

The authors wish to acknowledge the facilities provided and support extended by Dr. M.G. Shivaramu, Principal, Adichunchanagiri Institute of Medical Sciences during the entire period of the study.

#### REFERENCES

- Anafarta K, Bedük Y, Arikan, N. Principles of Urology. Ankara, Sun Publishing. 2007;18:122-4.
- [2] Kuster CE, Singer RS, Althouse GC. Determining sample size for the morphological assessment of sperm. *Theriogenology*. 2004;61:691-703.
- [3] Sánchez R, Villagrán E, Risopatrón J, Célis R. Evaluation of nuclear maturity in human spermatozoa obtained by sperm preparation methods. *Andrologia*. 1994;26:173-6.
- [4] Aksoy E, Aktan TM, Duman S, Cuce G. Assessment of spermatozoa morphology under light microscopy with different histologic stains and comparison of morphometric measurements. *Int J Morphol.* 2012;30:1544-50.
- [5] Parinaud J, Richoilley G, Moutaffian H, Vieitez G, Mieusset R. Are the characteristics of spermatozoa in the insemination medium useful for predicting in- vitro fertilization results? *Intl J of Androl.* 1996;19:1240-43.
- [6] Mehta RH, Makwana S, Ranga GM, Srinivasan RJ, Virk SS. Prevalences of oligozoospermia and azoospermia in male partners of infertile couples from different parts of India Asian J Androl. 2006;8:89-93.
- [7] Cooper TG, Noonan E, Eckardstein S, Auger J, Baker HWG, et al. World Health Organization reference values for human sperm characteristics. *Human reproduction update*. 2010;16:231-45.
- [8] Cipak A, Stanic P, Duric K, Serdar T, Suchanek E. Sperm morphology assessment according to WHO and strict criteria: method comparison and intra laboratory variability. *Biochemia Medica*. 2009;19:87-94.
- [9] Berman NG, Wang C, Paulsen CA. Methodological issues in the analysis of human sperm concentration data. J of Androl. 1996;17:68-73.
- [10] David S, James W, Pam F, Charlene K, Steven T. Sperm morphology, motility and concentration in fertile and infertile men. N Engl J Med. 2001;345:1388-93.
- [11] García-Herreros M, Aparicio IM, Barón FJ, García-Marín LJ, Gil MC. Standardization of sample preparation, staining and sampling methods for automated sperm head morphometry analysis of boar spermatozoa. *Int J Androl.* 2006;29:553-63.
- [12] Tartaglione CM, Ritta MN. Prognostic value of spermatological parameters as predictors of invitro fertility of frozen-thawed bull semen. *Theriogenology*. 2004;62:1245-52.

#### PARTICULARS OF CONTRIBUTORS:

- 1. Professor and HOD, Department of Pathology, Adichunchanagiri Institute of Medical Sciences, B. G. Nagar, Mandya District, Karnataka, India.
- 2. Associate Professor, Department of Pathology, Adichunchanagiri Institute of Medical Sciences, B. G. Nagar, Mandya District, Karnataka, India.
- Post Graduate, Department of Pathology, Adichunchanagiri Institute of Medical Sciences, B. G. Nagar, Mandya District, Karnataka, India.
  Post Graduate, Department of Pathology, Adichunchanagiri Institute of Medical Sciences, B. G. Nagar, Mandya District, Karnataka, India.
- Post Graduate, Department of Pathology, Adichunchanagiri Institute of Medical Sciences, B. G. Nagar, Mandya District, Karnataka, India.
  Assistant Professor, Department of Pathology, Adichunchanagiri Institute of Medical Sciences, B. G. Nagar, Mandya District, Karnataka, India.
- Assistant Professor, Department of Pathology, Adichardian Institute of Medical Sciences, B. G. Nagar, Mandya District, Karnataka, Inc.
  Tutor, Department of Pathology, Adichardnagiri Institute of Medical Sciences, B. G. Nagar, Mandya District, Karnataka, Inc.
- 7. Post Graduate, Department of Pathology, Adichunchanagiri Institute of Medical Sciences, B. G. Nagar, Mandya District, Karnataka, India.
- Assistant Professor, Department of Pathology, Affiliated to Rajiv Gandhi University of Health Sciences, Karnataka, India.

#### NAME, ADDRESS, E-MAIL ID OF THE CORRESPONDING AUTHOR:

Dr. Hemalatha Anthanahalli Lingappa,

No: 156, 12<sup>th</sup> Cross, 2<sup>nd</sup> Main, Jayanagar, Mysore- 570014, Karnataka, India. E-mail : halingappa@gmail.com

FINANCIAL OR OTHER COMPETING INTERESTS: None.

Date of Submission: Jan 30, 2015 Date of Peer Review: Mar 09, 2015 Date of Acceptance: Jun 08, 2015 Date of Publishing: Oct 01, 2015